Cranial Nerve Innervation to Ocular Tissues

Denise Goodwin, O.D., F.A.A.O.

1

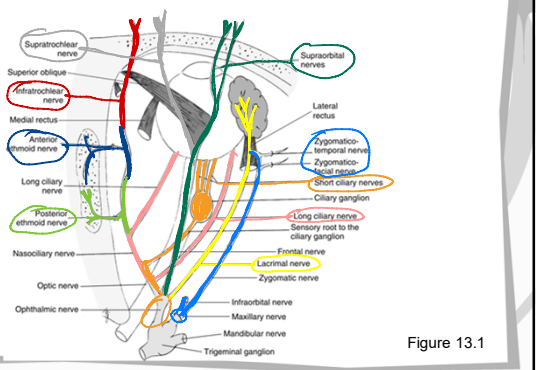


Figure 13.1

2



odermatol.com

medscape.com

Hutchinson sign

3

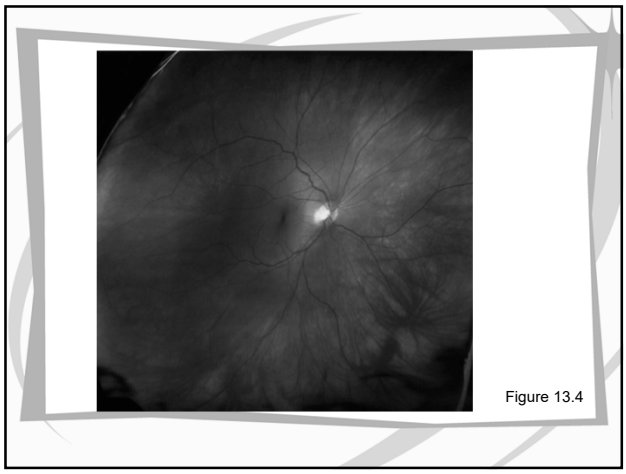


Figure 13.4

4

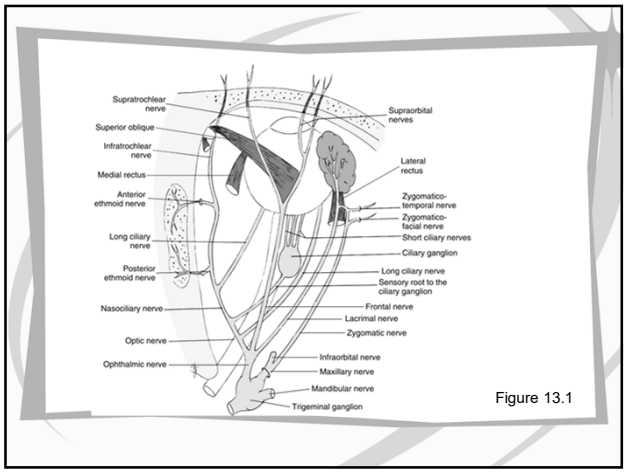


Figure 13.1

5

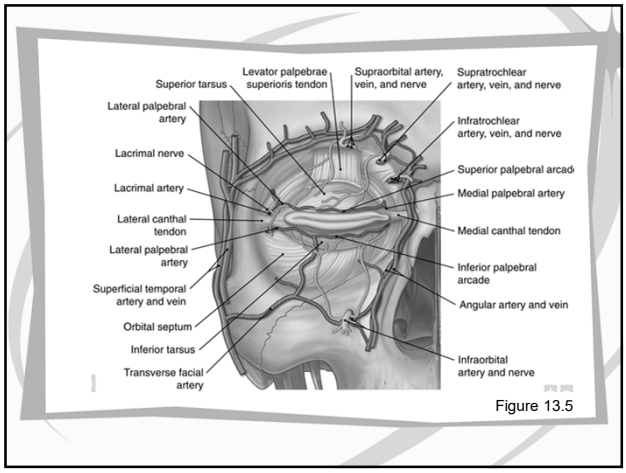


Figure 13.5

6

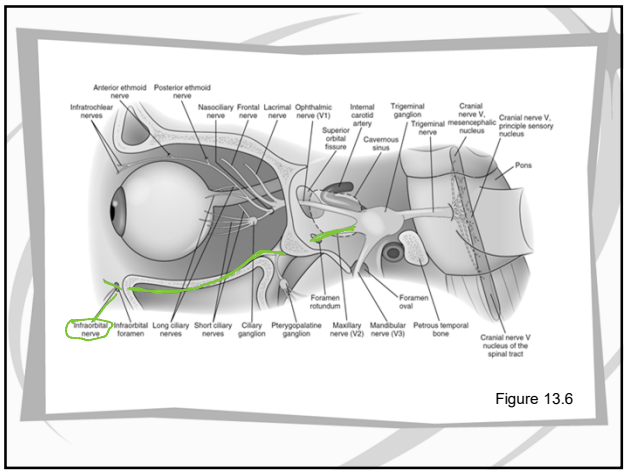


Figure 13.6

7



8

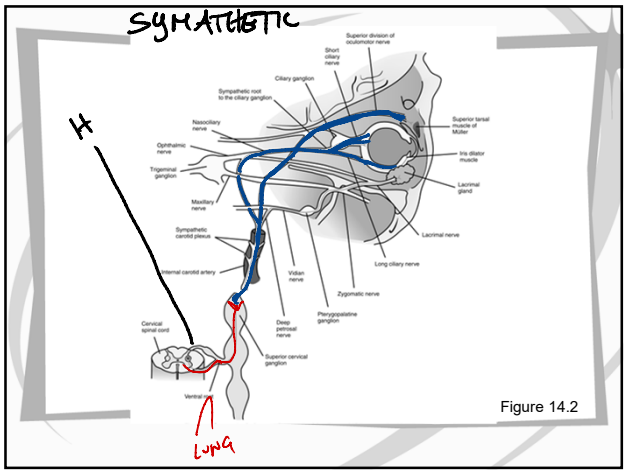
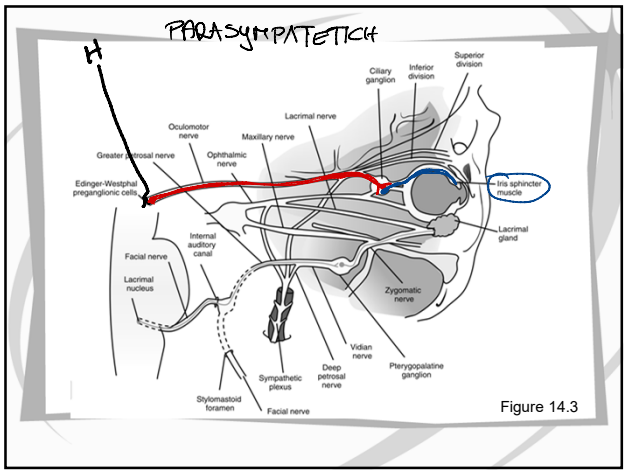
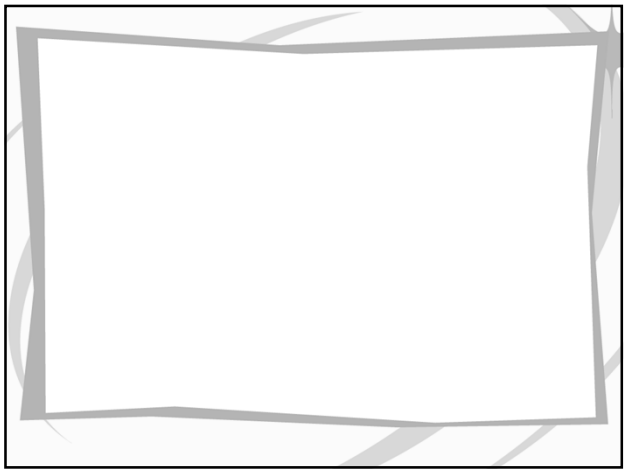


Figure 14.2

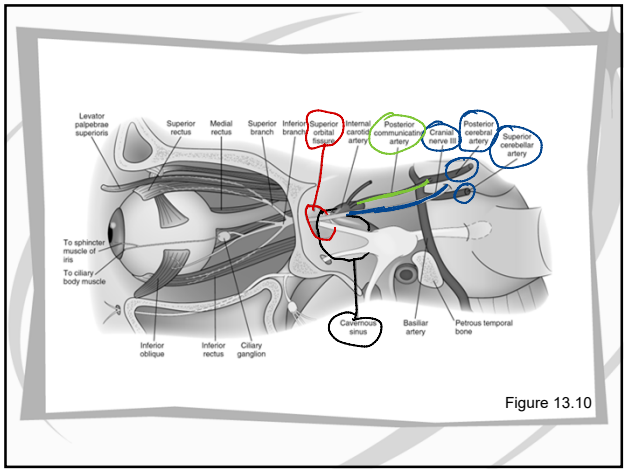
9


PARASYMPATETICH
H
Ciliary ganglion
Inferior division
Superior division
Lacrimal nerve
Oculomotor nerve
Maxillary nerve
Greater petrosal nerve
Ophthalmic nerve
Edinger-Westphal preganglionic cells
Iris sphincter muscle
Internal auditory canal
Lacrimal gland
Facial nerve
Lacrimal nucleus
Zygomatic nerve
Vidian nerve
Pterygopalatine ganglion
Sympathetic plexus
Deep petrosal nerve
Stylomastoid foramen
Facial nerve
Figure 14.3

10



14


Levator palpebrae superioris
Superior rectus
Medial rectus
Superior branch
Inferior branch
Superior orbital fissure
Internal carotid artery
Posterior communicating artery
Cranial nerve III
Posterior cerebral artery
Superior cerebellar artery
To sphincter muscle of iris
To ciliary body muscle
Cavernous sinus
Basilar artery
Petrous temporal bone
Inferior oblique
Inferior rectus
Ciliary ganglion
Figure 13.10

15

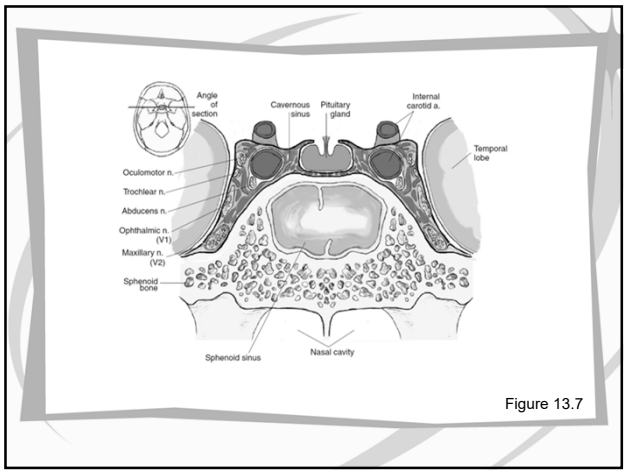


Figure 13.7

16

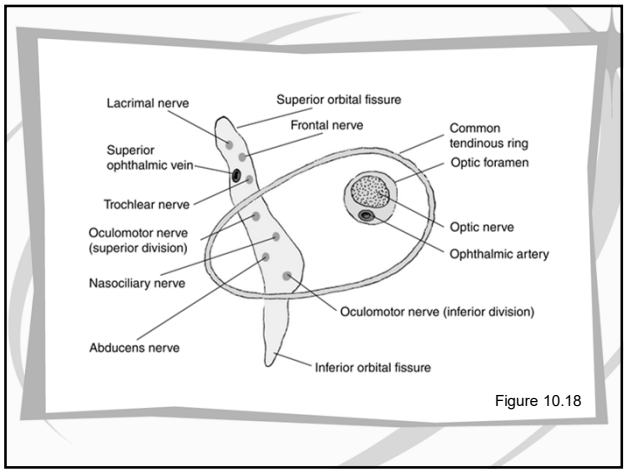


Figure 10.18

17

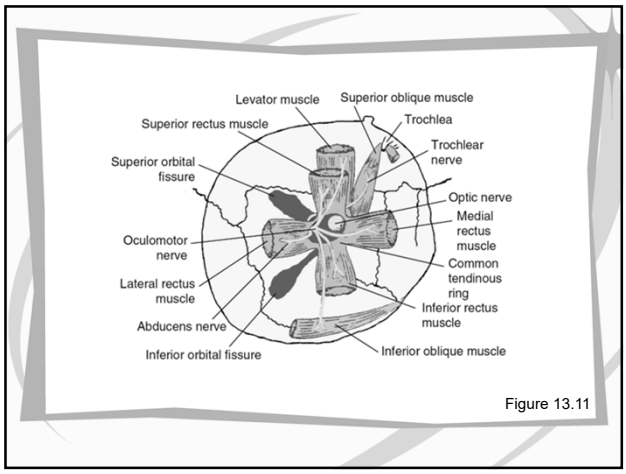


Figure 13.11

18

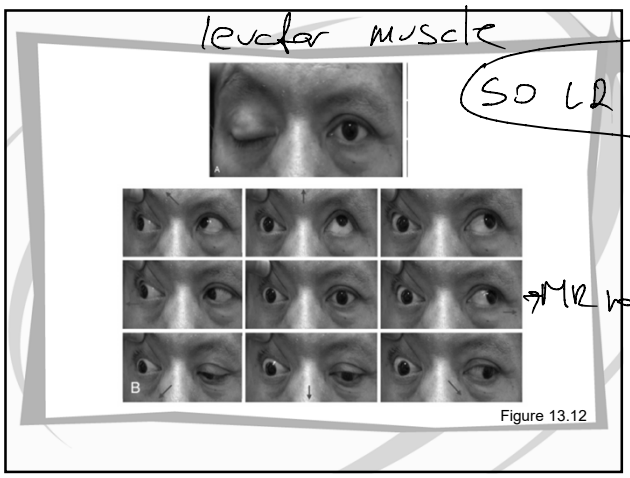


Figure 13.12

19

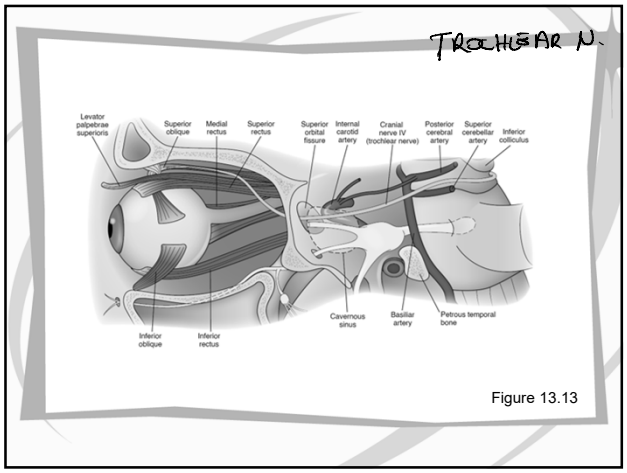


Figure 13.13

20

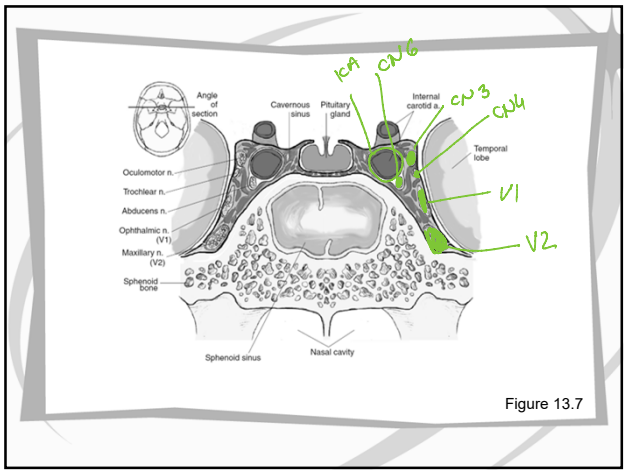


Figure 13.7

21

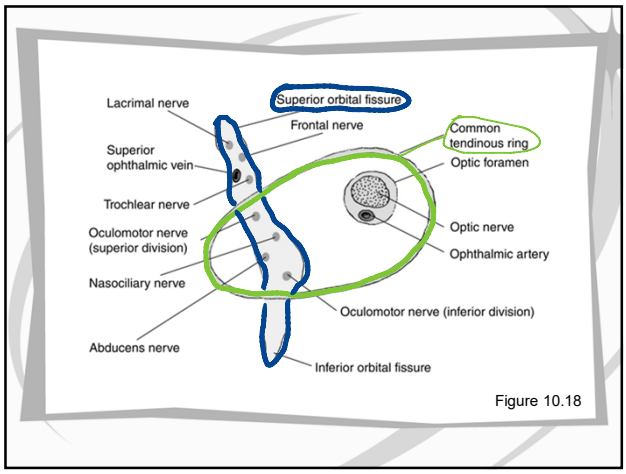


Figure 10.18

22

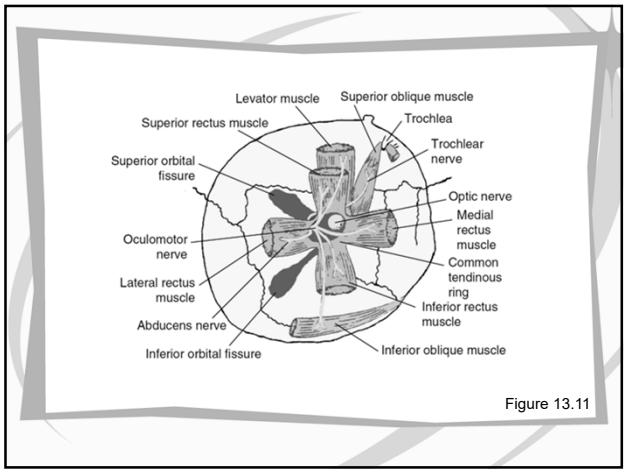


Figure 13.11

23

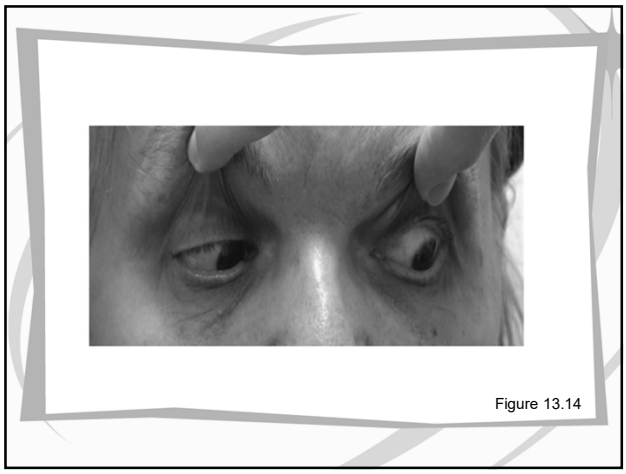


Figure 13.14

24

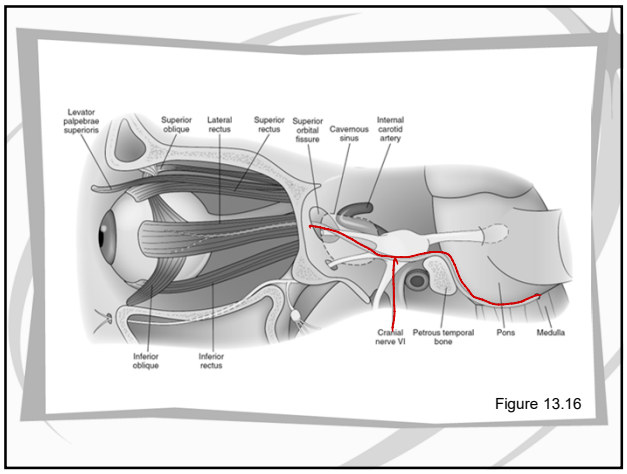


Figure 13.16

25

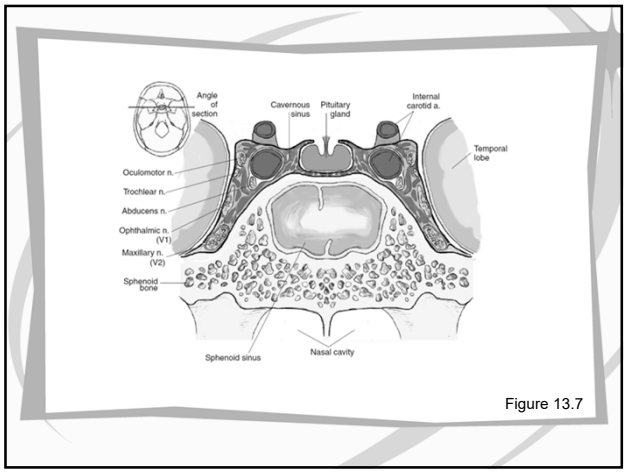


Figure 13.7

26

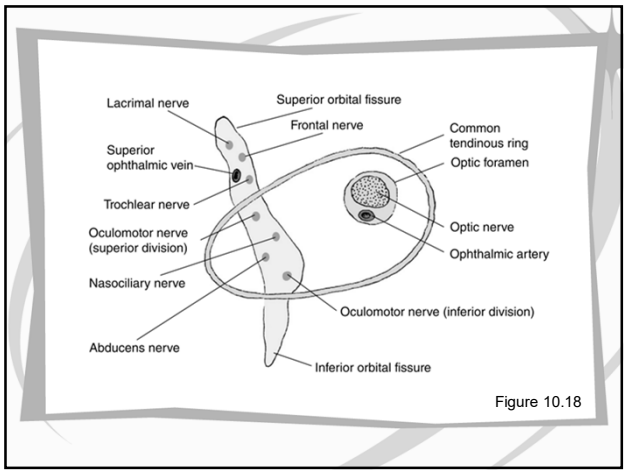


Figure 10.18

27

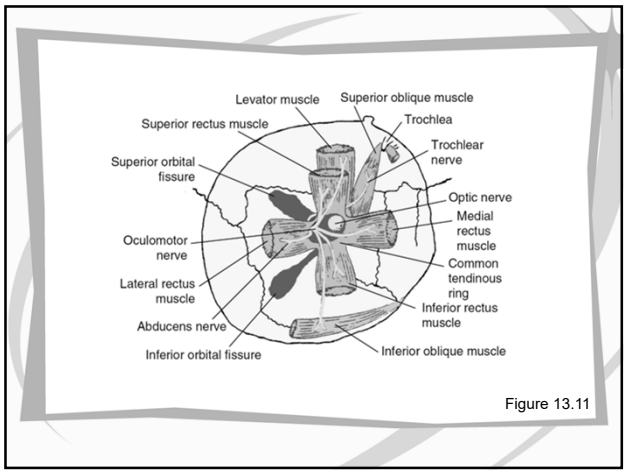
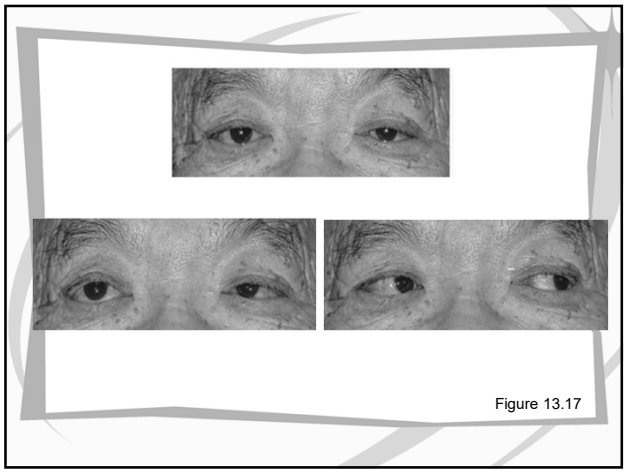


Figure 13.11

28


Figure 13.17

29

34